

AperTO - Archivio Istituzionale Open Access dell'Università di Torino

**Adult-onset autosomal recessive ataxia associated with neuronal ceroid lipofuscinosis type 5 gene (CLN5) mutations.**

**This is the author's manuscript**

*Original Citation:*

*Availability:*

This version is available <http://hdl.handle.net/2318/153157> since 2017-12-02T23:22:15Z

*Published version:*

DOI:10.1007/s00415-014-7553-y

*Terms of use:*

Open Access

Anyone can freely access the full text of works made available as "Open Access". Works made available under a Creative Commons license can be used according to the terms and conditions of said license. Use of all other works requires consent of the right holder (author or publisher) if not exempted from copyright protection by the applicable law.

(Article begins on next page)



# UNIVERSITÀ DEGLI STUDI DI TORINO

***This is an author version of the contribution published on:***

*Questa è la versione dell'autore dell'opera:*

*[J Neurol. 2015 Jan;262(1):173-8. doi: 10.1007/s00415-014-7553-y]*

***The definitive version is available at:***

*La versione definitiva è disponibile alla URL:*

*[<http://link.springer.com/article/10.1007%2Fs00415-014-7553-y>]*

# Adult-onset autosomal recessive ataxia associated with neuronal ceroid lipofuscinosis type 5 gene (*CLN5*) mutations

Cecilia Mancini,<sup>1\*</sup> Stefano Nassani,<sup>2\*</sup> Yiran Guo,<sup>3\*</sup> Yulan Chen,<sup>4</sup> Elisa Giorgio,<sup>1</sup> Alessandro Brussino,<sup>1</sup> Eleonora Di Gregorio,<sup>5</sup> Simona Cavalieri,<sup>5</sup> Nicola Lo Buono,<sup>1</sup> Ada Funaro,<sup>1</sup> Nicola Renato Pizio,<sup>2</sup> Bruce Nmezi,<sup>6</sup> Aija Kyttala,<sup>7</sup> Filippo Maria Santorelli,<sup>8</sup> Quasar S. Padiath,<sup>6</sup> Hakon Hakonarson,<sup>3,9</sup> Hao Zhang,<sup>4</sup> Alfredo Brusco,<sup>1,5</sup>

<sup>1</sup> University of Torino, Department of Medical Sciences, Italy

<sup>2</sup> Neurology Unit, Hospital of Lavagna, Italy

<sup>3</sup> Center for Applied Genomics, Children's Hospital of Philadelphia, Philadelphia, PA 19104, USA

<sup>4</sup> BGI-Shenzhen, Shenzhen, 518083, China

<sup>5</sup> Medical Genetics Unit, "Città della Salute e della Scienza" University Hospital, Torino, Italy

<sup>6</sup> Department of Human Genetics, Graduate School of Public Health, University of Pittsburgh, Pittsburgh, PA, USA

<sup>7</sup> National Institute for Health and Welfare (THL) Public Health Genomics Unit, FIN-00251 Helsinki, Finland.

<sup>8</sup> IRCCS Stella Maris, Pisa, Italy

<sup>9</sup> Department of Pediatrics, The Perelman School of Medicine, University of Pennsylvania, Philadelphia, PA 19104, USA

\* Equal Contribution

Corresponding author: Alfredo Brusco, University of Torino, Department of Medical Sciences, via Santena 19, 10126, Torino, Italy; e-mail: [alfredo.brusco@unito.it](mailto:alfredo.brusco@unito.it); phone: 00390116334480; fax:00390116706582;

Keywords: CLN5, ceroid lipofuscinosis, hereditary ataxias, SCAR

## ABSTRACT

Autosomal recessive inherited ataxias are a growing group of genetic disorders. We report two Italian siblings presenting in their mid-50s with difficulty in walking, dysarthria and progressive cognitive decline. Visual loss, ascribed to glaucoma, manifested a few years before the other symptoms. Brain MRI showed severe cerebellar atrophy, prevalent in the vermis, with marked cortical atrophy of both hemispheres. Exome sequencing identified a novel homozygous mutation (c.935G>A;p.Ser312Asn) in the ceroid neuronal lipofuscinosis type 5 gene (*CLN5*). Bioinformatics predictions and *in vitro* studies showed that the mutation was deleterious and likely affects ER-lysosome protein trafficking. Our findings support *CLN5* hypomorphic mutations cause autosomal recessive cerebellar ataxia, confirming other reports showing *CLN* mutations are associated with adult-onset neurodegenerative disorders. We suggest *CLN* genes should be considered in the molecular analyses of patients presenting with adult-onset autosomal recessive cerebellar ataxia.

## INTRODUCTION

The hereditary ataxias are a highly genetically heterogeneous group of disorders phenotypically characterized by gait ataxia, incoordination of eye movements, speech, and hand movements, and usually associated with cerebellar atrophy. Autosomal dominant forms typically have adult-onset; conversely autosomal recessive ataxias usually have onset in childhood [10]. Clinically and neuroradiologically these latter diseases overlap with milder forms of Neuronal Ceroid Lipofuscinosis (NCLs), a group of progressive neurodegenerative disorders characterized by the intralysosomal accumulation in both neural and peripheral tissues of autofluorescent, electron-dense cytoplasmic lipopigments (bearing close resemblance to lipofuscin)[1]. Clinically, NCLs are characterized by a variable combination of visual impairment, cerebellar ataxia, drug-resistant progressive myoclonic epilepsy, behavioral disturbances, mental deterioration, and early death [17]. NCLs are mainly transmitted with an autosomal recessive inheritance, though rare autosomal dominantly inherited forms have been described [11, 13, 23], and largely occur in infancy or preteen ages.

At present, fourteen NCL forms are recognized, with 13 disease genes (named *CLN*) identified and more than 400 mutations reported (NCL Mutation Database: [www.ucl.ac.uk/ncl/mutation](http://www.ucl.ac.uk/ncl/mutation)).

Here we describe an autosomal recessive form of adult-onset cerebellar ataxia associated with a novel *CLN5* missense change in two siblings.

## MATERIALS AND METHODS

We studied ATA-7-TO family originating from the North-West of Italy, in which the two affected sibling were born from first cousins parents. Genomic DNA was extracted from peripheral blood (Qiagen, Hilden, Germany) following the manufacturer instructions. Molecular testing was negative for SCA1, SCA2, and Friedreich Ataxia. Exome sequencing and data analysis was performed implementing a previously described procedure [9] (see supplement).

Validation of the mutation was performed by Sanger sequencing in all members of the family with

primers designed to the exon 4 region of *CLN5* (Reference sequence NM\_006493, NP\_006484.1). Informed consent was obtained from all participants, . The study is a retrospective case report that does not require ethics committee approval.

Human wild-type *CLN5*-pCMV (a.a. 1–407, *CLN5*-wt) and *CLN5*-pCMV carrying the Finnish major disease causing mutation p.Tyr392\* (*CLN5*-fin) have previously been described [16]. The *CLN5*-Ser312Asn vector was generated by *in vitro* mutagenesis, using the Quick Change site directed mutagenesis kit (Stratagene, La Jolla, CA, USA).

HEK293 cells were grown overnight on coverslips coated with gelatin 0.1% in 24-well chambers and cultivated in DMEM 10%FCS at 37°C and in presence of 5% CO<sub>2</sub>. Transient transfection with vectors containing *CLN5*-wt, *CLN5*-fin or *CLN5*-Ser312Asn cDNA was performed with Turbofect reagent (Thermo Fisher Scientific, Asheville, NC, USA) using the reported protocol [16] (see supplement).

## RESULTS

The 55-year-old proband (III-6 in figure 1A) was a woman who presented with gait instability, dysarthria, and a mild cognitive deficit. Her past medical history had been unremarkable until she first sought neurological expert consultation after age 50 because of unsteady gait. Neurologic examination at age 58 was significant for a slight attention deficit, modest nystagmus with vertical component, dysarthric slurred speech, mild head tremor, and truncal ataxia. We also observed mild dysmetria and dysdiadochokinesia, an ataxic gait and posture, normal sensation, and brisk deep reflexes in the four limbs with normal plantar flexor response. Somatosensory evoked potentials, electroencephalogram (EEG), and nerve conduction velocities were all normal, as well as routine blood tests (including blood count, total cholesterol, alpha-fetoprotein and vitamin E levels) . Brain CT scan and MRI at age 58 showed a marked cerebellar atrophy (more evident in the vermis than the hemispheres) with a severe bilateral cortical atrophy - mainly parietal and temporal - without focal lesions (Figure 1B, C).

At age 52, three years before recognition of her neurological symptoms, the patient complained visual problems that were initially attributed to glaucoma. Ophthalmological examination at age 58 revealed a limited visual field in both eyes with a paracentral scotoma in the left eye. Fundoscopy disclosed a bilateral pale and excavated optic disc consistent with a severe glaucoma but we could not exclude a previous lesion of the optic nerve.

At the age of 61 years, the patient showed a worsening of her dysarthria, could not walk without help, and showed a severe intentional tremor in the four limbs. Upon appropriate testing, including an age/education-adjusted Mini Mental State Examination (MMSE) score of 19.4/30, and a Montreal Cognitive Assessment score of 10/30, we also documented a more severe cognitive impairment with weakness especially in visual/spatial and executive tests, language, abstract symbolic reasoning and action planning. Conversely, time and space orientation, short term memory and calculation were relatively preserved.

Her elder brother (patient III-5 in figure 1A) was first examined when he was 61 years old. He presented with gait problems and dysarthria since age 56 with a slight worsening over the past five years. Neurological evaluation showed an ataxic-spastic gait, nystagmus in all directions, dysarthria with slurred speech, marked dysmetria in the lower limbs, and brisk and symmetric deep reflexes in the limbs. Muscle strength and tone, as well as sensation, were not affected. A mild cognitive deficit was also evident at clinical examination, but the patient refused further neuropsychological testing. As for her sister, case III-6, also had glaucoma. Brain MRI was not available.

We performed whole exome sequencing on III-5 and III-6 (71x and 68x coverage depth, respectively; sequencing statistics in Table S1). Assuming an autosomal recessive model of inheritance, we identified a single homozygous variant c.935G>A on chr13:77574815 in the *CLN5* gene, changing a Ser312 to Asn (NM\_006493, OMIM \*608102). This mutation was confirmed by Sanger sequencing (Figure 1D), in homozygosis in both affected siblings and in heterozygosis in

the unaffected brother III-4.

Serine 312 is a highly evolutionary conserved amino acid in vertebrates and its change was predicted to be deleterious using different bioinformatics tools (Table S2, figure S1). We evaluated the consequences of the p.Ser312Asn on CLN5 subcellular localization using immunofluorescence microscopy after HEK293 transfection (Figure 1E-G). Wild-type protein localized to lysosomal vesicles as expected [16], whereas both the CLN5-Ser312Asn and the CLN5-fin (Finnish mutation used as positive control) were retained in the Endoplasmic Reticulum (ER) compartment. Using cycloheximide, an inhibitor of cytoplasmic protein synthesis, we showed the complete disappearing of the fluorescence signal in cells carrying the CLN5-Ser312Asn indicating an intrinsic instability of the mutated proteins (Figure 1H-J).

## DISCUSSION

Approximately 5% of the *CLN* mutations have been associated with adult-onset neurological phenotypes (from 17 to 43 yrs) divided into three different subtypes: Kufs diseases, characterized by progressive myoclonus epilepsy and cognitive decline (Type A), or behavioral anomalies, dementia, motor dysfunction, ataxia and extrapyramidal and suprabulbar signs (Type B) [4, 18]; adult NCLs which include autosomal dominant Parry disease due to *DNJC5* mutations [13] and the recessive NCL type 11 associated with mutations in the progranulin gene [7](Table 1).

Ataxia is the first symptom in adult-onset Neuronal Ceroid Lipofuscinosis, often followed by rapid cognitive deterioration, epilepsy and retinal degeneration.

Using exome sequencing, we identified a homozygous c.935G>A (p.Ser312Asn) mutation in *CLN5* in two adult siblings initially presenting ataxia. Both bioinformatics analysis and functional studies in HEK293 cells support the pathogenetic role of the mutation. While the wild-type CLN5 co-localize with lysosomes [16], the p.Ser312Asn mutant protein was retained in the ER and did not reach the lysosome, in analogy with p.Tyr392\*, a previously well characterized *CLN5* protein change causing an infantile-onset NCL in Finnish population. Therefore, our data further sustain the



hypothesis that *CLN5* mutations, including the one identified, impact the ER-lysosomal trafficking [15, 16].

Remarkably, both our cases had the onset of their neurological manifestations after 50 yrs in the form of cerebellar ataxia with mild cognitive impairment, and represent the most late-onset cases associated with *CLN* mutations. Although features of glaucoma in both patients might be related to other processes, including aging, it is tempting to assume that ocular manifestations were part of the neurodegenerative process [24]. Most *CLN5* mutations result in a classical disease with onset between 4-7 yrs, and few mutations are also associated with juvenile to early-adult onset. Three cases were described with onset at 17 yrs, carrying respectively the p.Tyr258Asp homozygous mutation [8], or the compound heterozygous p.Cys126Tyr / p.Tyr374Cys or p.Thr303CysfsX10 / p.Tyr374Cys mutations [24]. *CLN5* disease-causing mutations are spread through the gene, and include missense, splicing and nonsense alterations ([www.ucl.ac.uk/ncl/mutation](http://www.ucl.ac.uk/ncl/mutation)). We hypothesize that the amino acid position and/or the chemical-physical change seen in our patients behaves as hypomorphic because it has a less severe impact on the protein function as compared to the other *CLN5* variants.

*TPP1*, whose canonical mutations cause NCL2, has also been recently associated with autosomal recessive ataxia SCAR7 [20], suggesting the existence of a novel category of adult-onset diseases associated with *CLN* mutations, presenting with cerebellar ataxia and progressive cognitive decline. These data indicate that *CLN2* and *CLN5* may be suspected in case of adult-onset autosomal recessive cerebellar ataxia, and foresees the identification of further *CLN* involved in adult-onset phenotypes.

## **ACKNOWLEDGMENTS**

We are grateful to the family members who participated in this study. We thank Dr. G.

D'Alessandro and Dr. E. Savin (S.C.d.U. Medical Genetics, "Città della Salute e della Scienza"

Hospital, Torino, Italy) for suggestions with immunofluorescence analysis and Ms. G. Casale for technical help with transfection experiments.

#### **FUNDING AGENCIES.**

This work was funded by Associazione E. E. Rulfo, PRIN 2010\_2011 (Grant 20108WT59Y) (to A. Brusco), a Research Grant from the Shenzhen Municipal Government of China (NO.CXZZ20130517144604091) to H. Jiang, funds from the University of Pittsburgh to Q. S. Padiath.

**CONFLICT OF INTEREST:** Yulan Chen and Hao Zhang are employees of BGI-Shenzhen. No further financial disclosure.

#### **ETHICAL STANDARDS**

This study has been performed in accordance with the ethical standards laid down in the 1964 Declaration of Helsinki. Written informed consent was obtained from the patient and approved by a local ethics committee.

## FIGURE LEGENDS

Figure 1. Pedigree, brain MRI, mutation and cellular analyses.

A. Pedigree of family ATA-7-TO suggested an autosomal recessive transmission due to parents consanguinity. B and C. Axial and sagittal T1-weighted brain resonance magnetic images in patient II-5 at 58 yrs. A marked cerebellar hemispheric and a more severe vermian atrophy is present. Supratentorial atrophy is also evident. D Mutation c.935G>A; p.Ser312Asn, affects a highly conserved amino acid (interspecies protein alignment is reported in figure S1). Panels E-J, localization of the p.Ser312Asn *CLN5* mutant protein in HEK293 transfected cells. E-G. HEK293 cells transfected with human wild-type *CLN5*, *CLN5-fin* and *CLN5-Ser312Asn* mutants respectively. Immunostaining using rabbit antibody against *CLN5* (1RmI-4) shows a diffuse punctate pattern for wild-type protein consistent with its known lysosomal localization [16] (panel E). Both mutants show a diffuse reticular staining, compatible with a ER retention (panels F and G). Panels H-J illustrate the effect of cycloheximide treatment on *CLN5* protein turnover (green). After three hours incubation with cycloheximide wild-type *CLN5* maintains a lysosomal localization, while *CLN5-fin* and *CLN5-Ser312Asn* mutants completely disappear from ER, as demonstrated by counter-staining with the ER marker PDI (in red).

## REFERENCES

1. Anderson GW, Goebel HH, Simonati A (2013) Human pathology in NCL. *Biochim Biophys Acta* 1832:1807-1826
2. Arsov T, Smith KR, Damiano J, Franceschetti S, Canafoglia L, Bromhead CJ, Andermann E, Vears DF, Cossette P, Rajagopalan S, McDougall A, Sofia V, Farrell M, Aguglia U, Zini A, Meletti S, Morbin M, Mullen S, Andermann F, Mole SE, Bahlo M, Berkovic SF (2011) Kufs disease, the major adult form of neuronal ceroid lipofuscinosis, caused by mutations in CLN6. *Am J Hum Genet* 88:566-573
3. Benitez BA, Alvarado D, Cai Y, Mayo K, Chakraverty S, Norton J, Morris JC, Sands MS, Goate A, Cruchaga C (2011) Exome-sequencing confirms DNAJC5 mutations as cause of adult neuronal ceroid-lipofuscinosis. *PLoS One* 6:e26741
4. Berkovic SF, Carpenter S, Andermann F, Andermann E, Wolfe LS (1988) Kufs' disease: a critical reappraisal. *Brain* 111 ( Pt 1):27-62
5. Bertoni A, Giuliano P, Galgani M, Rotoli D, Ulianich L, Adornetto A, Santillo MR, Porcellini A, Avvedimento VE (2011) Early and late events induced by polyQ-expanded proteins: identification of a common pathogenic property of polyQ-expanded proteins. *J Biol Chem* 286:4727-4741
6. Cadieux-Dion M, Andermann E, Lachance-Touchette P, Ansorge O, Meloche C, Barnabe A, Kuzniecky RI, Andermann F, Faught E, Leonberg S, Damiano JA, Berkovic SF, Rouleau GA, Cossette P (2013) Recurrent mutations in DNAJC5 cause autosomal dominant Kufs disease. *Clinical genetics* 83:571-575
7. Canafoglia L, Morbin M, Scaioli V, Pareyson D, D'Incerti L, Fugnanesi V, Tagliavini F, Berkovic SF, Franceschetti S (2014) Recurrent generalized seizures, visual loss, and palinopsia as phenotypic features of neuronal ceroid lipofuscinosis due to progranulin gene mutation. *Epilepsia* 55:e56-59
8. Cannelli N, Nardocci N, Cassandrini D, Morbin M, Aiello C, Bugiani M, Criscuolo L, Zara F, Striano P, Granata T, Bertini E, Simonati A, Santorelli FM (2007) Revelation of a novel CLN5 mutation in early juvenile neuronal ceroid lipofuscinosis. *Neuropediatrics* 38:46-49
9. Guo Y, Prokudin I, Yu C, Liang J, Xie Y, Flaherty M, Tian L, Crofts S, Wang F, Snyder J, Donaldson C, Abdel-Magid N, Vazquez L, Keating B, Hakonarson H, Wang J, Jamieson RV (2014) Advantage of Whole Exome Sequencing over Allele-specific and Targeted Segment Sequencing, in Detection of Novel TULP1 Mutation in Leber Congenital Amaurosis. *Ophthalmic Genet*
10. Jayadev S, Bird TD (2013) Hereditary ataxias: overview. *Genetics in medicine : official journal of the American College of Medical Genetics* 15:673-683
11. Kollmann K, Uusi-Rauva K, Scifo E, Tyynela J, Jalanko A, Braulke T (2013) Cell biology and function of neuronal ceroid lipofuscinosis-related proteins. *Biochim Biophys Acta* 1832:1866-1881
12. Kousi M, Lehesjoki AE, Mole SE (2012) Update of the mutation spectrum and clinical correlations of over 360 mutations in eight genes that underlie the neuronal ceroid lipofuscinoses. *Hum Mutat* 33:42-63
13. Noskova L, Stranecky V, Hartmannova H, Pristoupilova A, Baresova V, Ivanek R, Hulkova H, Jahnova H, van der Zee J, Staropoli JF, Sims KB, Tyynela J, Van Broeckhoven C, Nijssen PC, Mole SE, Elleder M, Kmoch S (2011) Mutations in DNAJC5, encoding cysteine-string protein alpha, cause autosomal-dominant adult-onset neuronal ceroid lipofuscinosis. *Am J Hum Genet* 89:241-252
14. Ramadan H, Al-Din AS, Ismail A, Balen F, Varma A, Twomey A, Watts R, Jackson M, Anderson G, Green E, Mole SE (2007) Adult neuronal ceroid lipofuscinosis caused by deficiency in palmitoyl protein thioesterase 1. *Neurology* 68:387-388

15. Savukoski M, Klockars T, Holmberg V, Santavuori P, Lander ES, Peltonen L (1998) CLN5, a novel gene encoding a putative transmembrane protein mutated in Finnish variant late infantile neuronal ceroid lipofuscinosis. *Nat Genet* 19:286-288
16. Schmiedt ML, Bessa C, Heine C, Ribeiro MG, Jalanko A, Kytölä A (2010) The neuronal ceroid lipofuscinosis protein CLN5: new insights into cellular maturation, transport, and consequences of mutations. *Hum Mutat* 31:356-365
17. Schulz A, Kohlschütter A, Mink J, Simonati A, Williams R (2013) NCL diseases - clinical perspectives. *Biochim Biophys Acta* 1832:1801-1806
18. Smith KR, Dahl HH, Canafoglia L, Andermann E, Damiano J, Morbin M, Bruni AC, Giaccone G, Cossette P, Saftig P, Grotzinger J, Schwake M, Andermann F, Staropoli JF, Sims KB, Mole SE, Franceschetti S, Alexander NA, Cooper JD, Chapman HA, Carpenter S, Berkovic SF, Bahlo M (2013) Cathepsin F mutations cause Type B Kufs disease, an adult-onset neuronal ceroid lipofuscinosis. *Hum Mol Genet* 22:1417-1423
19. Smith KR, Damiano J, Franceschetti S, Carpenter S, Canafoglia L, Morbin M, Rossi G, Pareyson D, Mole SE, Staropoli JF, Sims KB, Lewis J, Lin WL, Dickson DW, Dahl HH, Bahlo M, Berkovic SF (2012) Strikingly different clinicopathological phenotypes determined by progranulin-mutation dosage. *Am J Hum Genet* 90:1102-1107
20. Sun Y, Almomani R, Breedveld GJ, Santen GW, Aten E, Lefeber DJ, Hoff JI, Brusse E, Verheijen FW, Verdijk RM, Kriek M, Oostra B, Breuning MH, Losekoot M, den Dunnen JT, van de Warrenburg BP, Maat-Kievit AJ (2013) Autosomal recessive spinocerebellar ataxia 7 (SCAR7) is caused by variants in TPP1, the gene involved in classic late-infantile neuronal ceroid lipofuscinosis 2 disease (CLN2 disease). *Hum Mutat* 34:706-713
21. van Diggelen OP, Thobois S, Tilikete C, Zabet MT, Keulemans JL, van Bunderen PA, Taschner PE, Losekoot M, Voznyi YV (2001) Adult neuronal ceroid lipofuscinosis with palmitoyl-protein thioesterase deficiency: first adult-onset patients of a childhood disease. *Ann Neurol* 50:269-272
22. Velinov M, Dolzhanskaya N, Gonzalez M, Powell E, Konidari I, Hulme W, Staropoli JF, Xin W, Wen GY, Barone R, Coppel SH, Sims K, Brown WT, Zuchner S (2012) Mutations in the gene DNAJC5 cause autosomal dominant Kufs disease in a proportion of cases: study of the Parry family and 8 other families. *PLoS One* 7:e29729
23. Warriar V, Vieira M, Mole SE (2013) Genetic basis and phenotypic correlations of the neuronal ceroid lipofuscinoses. *Biochim Biophys Acta* 1832:1827-1830
24. Xin W, Mullen TE, Kiely R, Min J, Feng X, Cao Y, O'Malley L, Shen Y, Chu-Shore C, Mole SE, Goebel HH, Sims K (2010) CLN5 mutations are frequent in juvenile and late-onset non-Finnish patients with NCL. *Neurology* 74:565-571

Table 1. Adult onset forms of neuronal Ceroid Lipofuscinosis							
NCL category	GENE	Inheritance	Mutation	Number of Cases	Age at onset (yrs)	Phenotype at onset	Ref.
ANCL	<i>CLN1 (PPT)</i>	AR	p.Arg151* p.Gly108Arg	2	31-38	Psychiatric symptoms followed by ataxia, visual, verbal, and cognitive losses	[21]
	<i>CLN1 (PPT)</i>	AR	p.Arg151* p.Cys45Tyr	1	24	n.a.	[14]
	<i>CLN4a (DNAJC5)</i>	AD	p.Leu115Arg	1	34	Seizure, progressive dementia	[13]
	<i>CLN4b (DNAJC5)</i>	AD	p.Leu116del	1	25	Behavioural anomalies, seizure dementia, speech regression followed by ataxia	[13]
	<i>CLN5</i>	AR	p.Cys126Tyr p.Tyr374Cys	1	17	Cognitive regression and visual loss followed by seizure and motor difficulty	[24]
	<i>CLN5</i>	AR	p.Tyr303Cysfs*10 p.Tyr374Cys	1	17	Motor difficulty followed by seizure, visual loss and cognitive regression	[5]
	<i>CLN6</i>	AR	p.Tyr93Met p.Leu128Val	1	n.a.	n.a.	[12]
	<i>CLN11 (GRN)</i>	AR	p.Thr272Serfs*10	2	22-23	Visual failure and convulsion followed by ataxia	[19]
Type A KD	<i>CLN4a (DNAJC5)</i>	AD	p.Leu116del	1	26	Behavioural anomalies, followed by seizures	[22]
	<i>CLN4a (DNAJC5)</i>	AD	p.Leu116del	19	26-40	Myoclonus, Speech deterioration, Ataxia, Dementia	[6]
	<i>CLN4a (DNAJC5)</i>	AD	p.Leu115Arg	1	43	Myoclonus, Speech deterioration, Ataxia, Dementia	[6]

	<i>CLN4a (DNAJC5)</i>	AD	p.Leu116del	10	28-33	Myoclonus, Seizures, cognitive deterioration followed by motor impairment	[13]
	<i>CLN6</i>	AR	p.Leu47Phe	1	28	Myoclonus followed by ataxia and dementia. No visual loss.	[2]
	<i>CLN6</i>	AR	p.Arg6Thr	1	31	Seizures followed by myoclonus and dementia. No visual loss.	[2]
	<i>CLN6</i>	AR	p.Leu67Pro p.Arg103Gln	2	16-26	Myoclonus followed by seizures and dementia. No ataxia nor visual loss.	[2]
	<i>CLN6</i>	AR	p.Phe238Thr	3	17-51	Myoclonus, ataxia and cognitive decline	[2]
	<i>CLN6</i>	AR	p.Tyr50* p.Asn77Lys p.Ser308Thr	1	n.a.	n.a.	[2]
	<i>CLN6</i>	AR	p.Arg149His p.Pro297Leufs*53	2	35-43	Seizure or ataxia followed by tremor and dementia	[2]
Type B KD	<i>CLN4b (DNAJC5)</i>	AD	p.Leu115Arg	1	25	Behavioral anomalies, dementia	[3]
	<i>CLN6</i>	AD	p.Ala34Thr	1	37	Dementia followed by seizures	[2]
	<i>CLN13 (CTSF)</i>	AR	p.Gln321Arg	1	24	Seizures. Vision preserved	[18]
	<i>CLN13 (CTSF)</i>	AR	p.Gly458Ala p.Ser480Leu	2	22-32	Progressive cerebellar syndrome, ataxia, dysarthria. Vision preserved	[18]
	<i>CLN13 (CTSF)</i>	AR	p.Tyr231Cys p.Ser319Leufs*27	1	35	Cognitive decline, mild dysarthria, mild gait ataxia with tremor.	[18]

Figure 1.





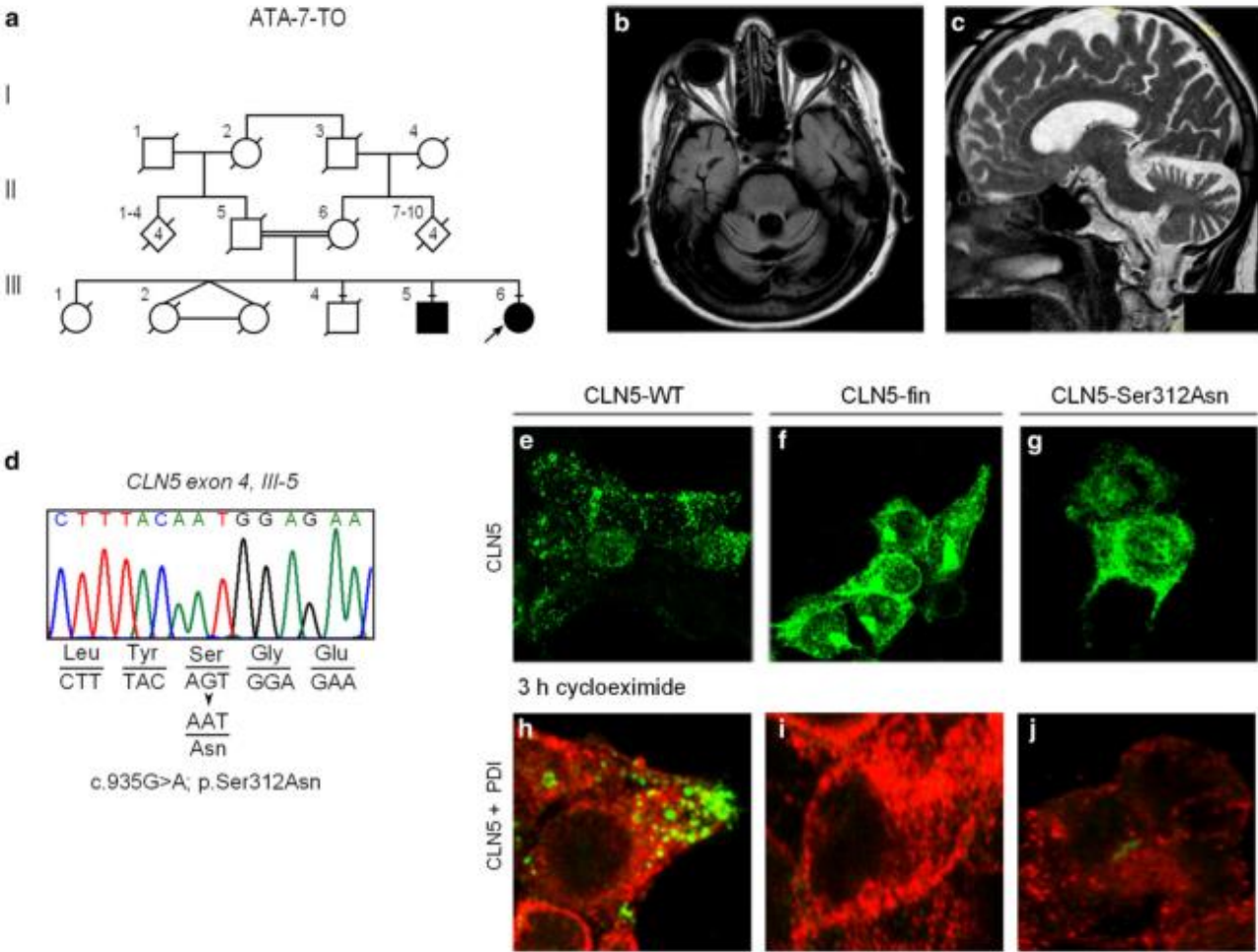

## Supplement

### **Materials and methods**

#### *Exome sequencing data analysis*

Briefly, we captured exonic regions from genomic DNA by using Agilent SureSelect Human All Exon kit, and performed pair-end sequencing on an Illumina HiSeq 2000. We followed two independent analysis workflows to perform sequencing read alignment, variant calling and variant annotation. In the first pipeline (P1), we employed Burrows-Wheeler alignment to map fastq files to the human reference genome (UCSC hg19)[11]. We called variants using Genome Analysis Tool Kit (GATK, version 1.4) [12] followed by functional annotation with Annovar [13] and SnpEff [14]. In the second pipeline (P2), we conducted alignment to UCSC hg19 by Short Oligonucleotide Analysis Package (SOAP, version2.21) [15], then used SOAPSnp (version 1.05) [16] to identify single nucleotide variants (SNVs) as well as GATK [12] to detect small insertion-deletions (indels). We annotated variants by BGI's self-developed scripts in the second pipeline. We assumed an autosomal recessive inheritance model, and filtered variants generated in each pipeline, as described in supplement.

First we retained homozygous mutations shared by both affected individuals, and excluded variants that meet any of the following criteria: 1) intronic regions >20bp from exon boundaries; 2) synonymous changes; 3) minor allele frequency (MAF) > 0.5% in one of the following databases: dbSNP135 (<http://www.ncbi.nlm.nih.gov/snp>), 1000 Genomes Project (n = 1,092 genotyped samples) ([www.1000genomes.org](http://www.1000genomes.org)), HapMap Project (n = 1,301 genotyped samples) (<http://hapmap.ncbi.nlm.nih.gov>), NHLBI Exome Sequencing Project (n = 6,500 exomes) (<https://esp.gs.washington.edu/drupal/>), CAG-CHOP (n = 669 exomes), or BGI internal controls (n = 1,414). We particularly considered variants close to splice sites and frameshift indels. Next, we prioritized the resulting variant list according to evolutionary conservation and filtered out regions with PhyloP [18] value<0.95; then retained variants predicted as “deleterious/damaging” by PolyPhen [19] and SIFT [20]. At last, we considered biological and clinical relevance of cerebellar

ataxia for the identified candidates.

### *Immunofluorescence*

Forty-eight hours after transfection, cells were fixed in ice-cold methanol for 3 min and then blocked with 0.5% bovine serum albumin (BSA) in phosphate buffered-saline (PBS) for 30 minutes. In the cycloheximide experiment, cells were treated with 50µg/ml cycloheximide (Sigma-Aldrich, St. Louis, Missouri, USA) to stop protein synthesis for three hours prior to fixing. For co-localization studies we used primary antibodies against PDI for ER staining (1:200) (Sigma-Aldrich, St. Louis, Missouri, USA). CLN5 –antibody (1RmI-4) was used with dilutions previously reported in [21]. Primary and secondary antibodies were diluted in blocking buffer and incubated for 1 hr respectively at 37°C or room temperature. Stained coverslips were visualized using Olympus confocal microscope (Olympus, Center Valley, PA, 18034, USA).

Table S1. Sequencing summary statistics for the samples, as well as variant numbers called by CAG and BGI pipelines P1 and P2, respectively. Qualified variants mean those fall in exonic regions or at splicing donor/recipient sites.

Sample	Family relationship	Total reads mapped to genome (Mb)	Total data on target region (Gb)	Mean depth of target region	Coverage of target region (%)	Total SNV's called (P1/P2)	Qualified SNV's called (P1/P2)	Total indel's called (P1/P2)	Qualified indel's called (P1/P2)
III-5	Affected brother	41.67	3.15	68.50	98.82	39,981/79,214	16,366/17,567	6,388/5,926	620/697
III-6	Affected sister	43.38	3.26	71.11	98.98	44,979/84,423	16,682/17,980	7,060/6,237	630/718

Table S2: *In silico* prediction of the p.Ser312Arg mutation on CLN5 protein

Software	Score	Predicted effect	Web site
SIFT	0	Deleterious	<a href="http://sift.bii.a-star.edu.sg/">http://sift.bii.a-star.edu.sg/</a>
Mutation T@ster	46	Disease causing	<a href="http://www.mutationtaster.org/">www.mutationtaster.org/</a>
MAPP	0.001664	Bad	<a href="http://mendel.stanford.edu/sidowlab/downloads/MAPP/index.html">http://mendel.stanford.edu/sidowlab/downloads/MAPP/index.html</a>
Polyphen 2	1.0	Probably Damaging	<a href="http://www.genetics.bwh.harvard.edu/pph2/">www.genetics.bwh.harvard.edu/pph2/</a>
I-MUTANT	2	Reduced Stability	<a href="http://folding.biofold.org/i-mutant/i-mutant2.0.html">http://folding.biofold.org/i-mutant/i-mutant2.0.html</a>

Figure S1. Evolutionary conservation of Serine 312 in vertebrates

	312						
	F	L	Y	S	G	E	P
Homo Sapiens	F	L	Y	S	G	E	P
Pan Troglodytes	F	L	Y	S	G	E	P
Mus Musculus	F	L	Y	S	G	E	P
Equus caballus	F	L	Y	S	G	E	P
Canis familiaris	F	L	Y	S	G	E	P
Loxodonta africana	F	L	Y	S	G	E	P
Gallus Gallus	I	L	F	S	G	E	P
Xenopus Tropicalis	L	L	Y	S	G	E	P
Danio Rerio	Y	L	Y	S	G	E	P